## **Additional Materials**

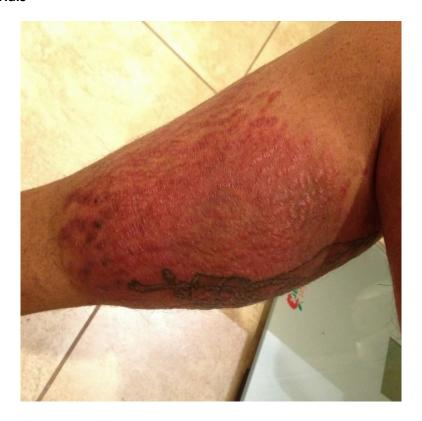

Figure 1 Patient photo of dermal cryptococcus in January 2015.

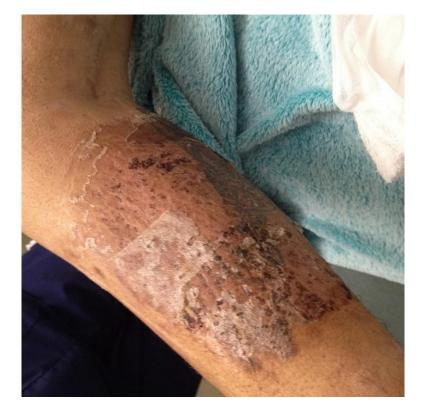

Figure 2 Patient photo of dermal cryptococcus in late February 2015.